### **CASE REPORT**

**Open Access** 



# Severe Chikungunya infection in Northern Mozambique: a case report

Mussa Manuel Aly<sup>1</sup>, Sadia Ali<sup>2</sup>, Argentina Felisbela Muianga<sup>2</sup>, Vanessa Monteiro<sup>2</sup>, Jorge Galano Gallego<sup>3,4</sup>, Jacqueline Weyer<sup>5</sup>, Kerstin I. Falk<sup>6,7</sup>, Janusz Tadeusz Paweska<sup>5,8</sup>, Julie Cliff<sup>9</sup> and Eduardo Samo Gudo<sup>2\*</sup>

#### Abstract

**Background:** Although Chikungunya virus has rapidly expanded to several countries in sub-Saharan Africa, little attention has been paid to its control and management. Until recently, Chikungunya has been regarded as a benign and self-limiting disease. In this report we describe the first case of severe Chikungunya disease in an adult patient in Pemba, Mozambique.

**Case presentation:** A previously healthy 40 year old male of Makonde ethnicity with no known past medical history and resident in Pemba for the past 11 years presented with a severe febrile illness. Despite administration of broad spectrum intravenous antibiotics the patient rapidly deteriorated and became comatose while developing anaemia, thrombocytopenia and later, melaena. Laboratory testing revealed IgM antibodies against Chikungunya virus. Malaria tests were consistently negative.

**Conclusions:** This report suggests that Chikungunya might cause unsuspected severe disease in febrile patients in Mozambique and provides insights for the improvement of national protocols for management of febrile patients in Mozambique. We recommend that clinicians should consider Chikungunya in the differential diagnosis of febrile illness in locations where *Aedes aegypti* mosquitos are abundant.

Keywords: Case reports, Chikungunya, Arboviruses, Fever, Mozambique

#### Background

Chikungunya virus (CHIKV), an arthropod borne virus transmitted to humans primarily by the *Aedes aegypti* mosquito, has recently emerged as a serious public health threat [1, 2]. This virus has spread at an alarming rate in the last decade, causing several outbreaks in sub-Saharan Africa [3–6], Asia [7–9], Europe [10, 11] and the Americas [12–15].

Until recently, CHIKV infection has been regarded as a benign and self-limiting disease, characterized by the presence of arthralgia, fever and rash [16-18]. But the occurrence of a massive CHIKV outbreak on Reunion Island in 2005–2006, with an estimated 266,000 cases including 254 deaths, challenged the previous belief that

\*Correspondence: esamogudojr@gmail.com

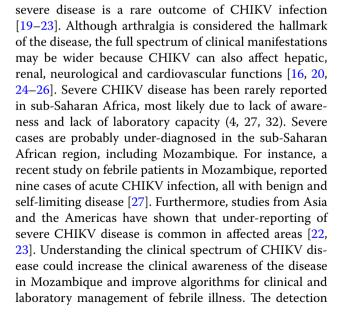



© The Author(s) 2017. This article is distributed under the terms of the Creative Commons Attribution 4.0 International License (http://creativecommons.org/licenses/by/4.0/), which permits unrestricted use, distribution, and reproduction in any medium, provided you give appropriate credit to the original author(s) and the source, provide a link to the Creative Commons license, and indicate if changes were made. The Creative Commons Public Domain Dedication waiver (http://creativecommons.org/ publicdomain/zero/1.0/) applies to the data made available in this article, unless otherwise stated.

<sup>&</sup>lt;sup>2</sup> National Institute of Health, Ministry of Health, Av Eduardo Mondlane 1008, Ministry of Health Main Building, 2nd Floor, PO Box 264, Maputo, Mozambique

Full list of author information is available at the end of the article

of a case of Chikungunya may also increase institutional and government awareness of the need to develop epidemiological tools to improve reporting and analysis of routine data in order to allow periodic disclosure of information and promote the exchange of experiences between different provinces and municipalities. Here, we describe the first case of CHIKV disease with a severe clinical course from an adult patient in Pemba, situated in northern Mozambique. Of note, Pemba was hit by an outbreak of Dengue during the same period [28].

#### **Case presentation**

A previously healthy 40 year old male of Makonde ethnicity, resident in Pemba for the past 11 years with no other known past medical history except controlled hypertension was admitted to Pemba Provincial Hospital on April 16th, 2014, complaining of 2 days of fever, chills, malaise, general weakness and prostration, with no headache, arthralgia or myalgia.

Upon admission, the patient was immediately tested for malaria as per the national algorithm using a Rapid Diagnostic Test (Malaria Ag P.f, SD BIOLIN, Alere) and found to be negative (see Table 1). Physical examination showed an axillary temperature of 38.2 °C, blood Page 2 of 6

pressure of 110/75 mmHg and an undifferentiated skin rash. Neither skin nor mucosal haemorrhages nor oedema were present. Table 1 shows the results of all laboratory tests. A full blood count and clinical chemistry measurements showed leukocytosis [white blood count (WBC) =  $15.7 \times 10^3$  cell/mm<sup>3</sup>], lymphocytosis [Lymphocytes (Ly) =  $6.9 \times 10^3$  cell/mm<sup>3</sup>], severe thrombocytopenia [Platelets (PLT) =  $33 \times 10^3$  cell/  $mm^3$ ), anaemia [Haemoglobin (Hgb) = 9.8 gr/dL] and an elevated level of Alanine Amino Transferase (ALT = 245 U/L). Blood levels of glucose and urea were slightly elevated. The laboratory did not have the capacity to perform a blood culture. Despite treatment with broad spectrum antibiotics, the patient's condition progressively worsened over the following 2 days, with a continuing high fever and the development of headache, dizziness, symmetrical polyarthralgia and melaena. On day two after admission the Hgb had dropped to 6.2 g/dL and the platelet count had increased slightly to 56  $\times$  10<sup>3</sup> cell/mm<sup>3</sup>. On day three the patient worsened and he was admitted to the intensive care unit where he received 3 units of whole blood. Deterioration continued on day four and the patient became comatose. Neither an electroencephalogram (EEG)

Table 1 Patient's laboratory result
-------------------------------------

Parameter	Day 1	Day 2	Day 3	Day 4	Day 7	Day 12	Day 19	Day 44
White blood cells (10 <sup>3</sup> cell/mm <sup>3</sup> )	15.7	26.7	28.8	21.7	16.4	5.8	9.2	8.3
Lymphocytes (10 <sup>3</sup> cell/mm <sup>3</sup> )	6.9	13.4	11.0	10.3	9.0	2.9	1.89	3.1
Lymphocytes (%)	43.9	50.1	38.3	47.6	59.0	49.7	20.5	37.3
Neutrophils (10 <sup>3</sup> cell/mm <sup>3</sup> )	-	-	13.2	8	-	2.05	6.5	4.4
Neutrophils (%)	-	-	45.9	36.8	-	35.2	70.8	53.5
Haemoglobin (g/dL)	9.8	6.2	6.1	6.6	8.8	10.0	10.4	11.9
Red blood cells (10 <sup>6</sup> cell/mm <sup>3</sup> )	4.4	2.61	2.47	2.85	3.67	4.14	4.25	4.83
Haematocrit (%)	33	19.2	19.7	21	29.9	33.3	34.2	38.0
Mean cell volume (fL)	74.3	75.6	79.8	76.8	81.5	80.4	80.5	78.7
Platelets (10 <sup>3</sup> cell/mm <sup>3</sup> )	33	56	164	222	182	420	337	396
Glucose (mmol/L)	9.11	nt	nt	nt	4.06	5.0	nt	nt
AST (U/L)	0.7	nt	nt	nt	2.54	129.8	nt	nt
ALT (U/L)	245	nt	nt	nt	155	154	nt	
ALP (g/L)	nt	nt	nt	nt	nt	nt	nt	118
Direct bilirubin (µmol/L)	nt	nt	nt	nt	5.4	2.64	nt	1.35
Total bilirubin (µmol/L)	nt	nt	nt	nt	5.7	10.39	nt	4.40
Creatinine (µmol/L)	89.9	nt	nt	nt	83.02	85.2	nt	81.3
Urea (mmol/L)	14.2	nt	nt	nt	nt	3.3	nt	5.3
Uric acid (µmol/L)	nt	nt	nt	nt	374.9	324.1	nt	nt
Sodium (mmol/L)	nt	nt	nt	nt	nt	nt	nt	139.4
Potassium (mmol/L)	nt	nt	nt	nt	nt	nt	nt	4.3
Albumin (g/L)	nt	nt	nt	nt	nt	nt	nt	41.9
Plasmodium falciparum	Neg	nt	Neg	Neg	nt	nt	nt	Neg

AST aspartate aminotransferase, ALT alanine aminotransferase, ALP alkaline phosphatase, nt not tested, Neg negative

nor brain scan were performed, as these technologies are not available in most hospitals in Mozambique, including Pemba Provincial Hospital. Malaria tests performed on days one, three and four were all negative. Results of a urine test performed on day four found that cyto-chemical parameters were within the normal range (pH = 6.8, specific density = 1025, nitrite, protein, ketone, bilirubin and blood all negative, leukocytes =  $4/\mu$ L and red blood cells =  $2/\mu$ L). Urine culture was negative. During hospitalization the patient was treated with the following antibiotics: ceftriaxone, ciprofloxacin and ampicillin.

The broad spectrum antibiotic therapy was continued since leukocytosis and lymphocytosis persisted. On day five the patient began to recover and woke from coma. Blood pressure remained controlled throughout the admission.

The patient's clinical presentation improved progressively and on day seven the Hgb level was 8.8 g/ dL, the leukocyte count and ALT level had dropped to  $16.4 \times 10^3$  cell/mm<sup>3</sup> and 155 U/L, respectively, and the platelet count had increased to  $182 \times 10^3$  cell/mm<sup>3</sup>. He was discharged from hospital on the same day with intermittent low grade melaena, but with neither epigastric pain nor hematemesis. On day 12 he returned for a follow-up visit and presented a normal leukocyte, lymphocyte and platelet count, the Hgb had increased to 10 g/ dL, but the ALT was still slightly elevated at 155 U/L. The patient reported continuing intermittent low grade melaena.

On day 40, the patient complained of malaise and intermittent low grade melaena and was transferred to a private hospital in Maputo City, the capital of the country, where he was followed up as an outpatient. On day 44 various tests were performed, including full blood count, chest X ray and clinical chemistry, but all were normal (see Table 1). Upper gastrointestinal endoscopy showed no evident cause of melaena: the oesophagus, stomach and duodenum were normal. Colonoscopy was also normal.

Blood samples were sent to the Centre for Emerging and Zoonotic Diseases of the National Institute of Communicable Disease in South Africa for Dengue testing. No serological evidence of Dengue was found using an in house developed haemagglutination inhibition test (HAI) and a commercial Dengue IgM capture Enzyme Linked Immunoabsorbent Assay (ELISA, Panbio, Australia). In addition, the sample was submitted to a wider arboviral screen, and was positive for CHIKV using the CHIKV HAI and commercial IgM ELISA for CHIKV (Eurommune, Germany). These findings clearly point to a recent infection by CHIKV. The patient was treated with antacids and antibiotics. At the follow up visit on day 60 he had completely recovered and was without melaena or any other remaining sequelae.

#### Discussion

Despite the recent expansion of CHIKV globally, very little attention has been paid to its management and control in sub-Saharan Africa, as most of the reported cases in the region are described as self-limiting with a benign outcome [4, 6, 29]. In this manuscript we describe a case in northern Mozambique of recent severe CHIKV disease complicated by upper digestive haemorrhage, severe anaemia, thrombocytopenia, and rapid progression to coma.

Malaria was excluded, as test results were consistently negative. Bacteraemia was initially suspected as the patient had a leukocytosis, but the worsening of the disease irrespective of the intensive administration of broad spectrum antibiotics suggested a nonbacterial aetiology. The inability to perform haemoculture due to lack of laboratory capacity is a limitation of this study. Additionally, the presence of thrombocytopenia, upper digestive haemorrhage and, more importantly, the presence of symmetrical polyarthralgia and skin rash was suggestive of mosquito borne viral disease. The concomitant occurrence of a Dengue outbreak in Pemba during the same period also represents a strong argument in favour of infection by a mosquito borne virus [28, 30].

Other causes of haemorrhage that might occur in this region were considered as part of the differential diagnosis. Among the potential causes, leptospirosis and rickettsiosis were considered unlikely, as the patient did not report any exposure to an environment where these pathogens might occur. Also, the patient did not improve despite administration of broad spectrum antibiotics known to be effective against these diseases. Leptospirosis was also excluded because the signs and symptoms of severe disease were absent and as such, renal function was normal throughout the disease, jaundice was absent, the bilirubin level was normal, and no respiratory distress was observed. Hantavirus was also excluded as renal and respiratory dysfunction were absent and also because the occupational and residence history of the patient did not suggest exposure to rodents or places with poor sanitation. Strong arguments in favour of CHIKV are the presence of symmetrical polyarthralgia, skin rash and thrombocytopenia as shown in previous reports during CHIKV outbreaks in other countries [16, 31].

As in this patient, elevated white cell counts have previously been noted in case reports of patients with severe CHIKV disease [32–35]. A recent study by Rolle et al. [36] to assess predictive factors for severe forms of CHIKV disease found higher leukocyte counts in patients with severe disease. The leukocyte count may also be used to distinguish CHIKV from Dengue. Laoprasopwattana et al. [34] proposed that a white cell count of >5000 cells/mm<sup>3</sup> could help in the differential diagnosis of CHIKV and Dengue infection. Lee et al. in a study conducted in Singapore also demonstrated that the presence of elevated counts of leukocytes was a strong predictor variable to differentiate CHIKV infected patients from Dengue infected patients [37]. Indeed Rolle et al. [36] in Guadeloupe, Kee et al. [38] in Singapore and Chua et al. [39] in Malaysia also found that patients with severe CHIKV infection had a higher leukocyte count and their urine and/or blood culture results were negative. If presence of leukocytosis represents a predictive variable for severity, a consequence of CHIKV infection, or a mere coincidence still deserves a comprehensive investigation, especially in view of the growing number of reported cases of CHIKV infected patients with leukocytosis. Other studies have found contradictory data, with CHIKV infected patients presenting equivalent [40] or lower leukocyte counts [16, 17] compared to uninfected patients. Nonetheless, during the literature review we found at least three authors arguing that CHIKV infection may lead to sepsis, which might explain the presence of leukocytosis [33, 36, 41].

Haemorrhagic signs, although rare, can occur in CHIKV infected patients, as shown in several reports [31, 40, 42]. They were reported in 6.4% of CHIKV infected patients in Reunion Island [31] and 2.2% of patients in Gabon [40]. Other causes of upper digestive haemorrhage were excluded by intestinal endoscopy and colonoscopy.

Brain involvement and encephalitis have been repeatedly reported in patient series, mostly in India [43–46] and Reunion Island [20, 47, 48], showing that neurological involvement is not a rare event during CHIKV infection. Encephalitis with alteration of consciousness is considered the most common neurological manifestation of CHIKV infection [26, 41, 43, 49] and is an important cause of death [45, 48]. The unavailability of an EEG and brain scan is a limitation, although Rajapakse et al. [26], in a review of atypical manifestations of CHIKV infection, suggest that, from the limited evidence available, EEG changes appear to be non-specific. Knowledge of the value of neuroimaging is limited.

Of note, the literature reviews conducted by Rajapakse et al. [26] and Arpino et al. [49], as well as a series of case reports by Taraphdar et al. [46], described the development of neurological manifestation a few days after disease onset, with recovery a few days later, corroborating the findings in our patient. The mechanisms leading to encephalitis are not well understood, but previous authors have speculated that persistence of the virus or an inappropriate immune response might be considered [43]. Renal and liver function tests were mostly within normal ranges, except for ALT, which was persistently elevated, and urea, which was slightly elevated on admission. Elevated levels of ALT have also been noted in previous case reports of CHIKV [16, 17, 32, 40].

Blood glucose was also slightly elevated on admission. Based on this report, we believe that in Mozambique and other sub-Saharan countries, severe cases of CHIKV infection may be more frequent than previously thought, because most of severe cases are misdiagnosed as malaria or other diseases. Our assumptions are strongly corroborated by findings of two studies conducted in India and Colombia, which showed that deaths were rarely reported during CHIKV outbreaks, although statistical projections demonstrated that in fact, dozens or hundreds of deaths had occurred during the same period [22, 23]. In addition, an increased frequency of severe CHIKV disease has been reported in recent outbreaks in Reunion Island and India [20, 23, 26], suggesting that the benign nature of CHIKV disease should be reconsidered. As such, we argue that severe cases of CHIKV infection are likely more frequent in Mozambique and other sub-Saharan countries than previously suspected.

There was a delay to test and confirm the presence of IgM antibodies against CHIKV, as laboratory capacity was unavailable in country. The sample was, therefore, tested in a regional laboratory in South Africa. The lack of laboratory capacity to support clinical suspicion is a serious challenge to the proper management of febrile illness in Mozambique. Other reasons that are known to contribute to under diagnosis of CHIKV are, (1) similar clinical presentation to malaria and Dengue and (2) lack of clinical awareness of CHIKV, as data on the epidemiology of CHIKV in Mozambique and other sub-Saharan African countries are scarce [50, 51].

#### Conclusions

This report suggests that CHIKV may cause unsuspected severe disease in febrile patients in Mozambique. Most likely, these cases are misdiagnosed and treated with anti-malarial drugs or antibiotics. This case report provides insights for the improvement of national protocols for management of febrile patients in Mozambique and we recommend that clinicians should consider CHIKV in the differential diagnosis of febrile illness in locations where *A. aegypti* mosquito is abundant.

#### Abbreviations

ALP: alkaline phosphatase; ALT: alanine amino transferase; AST: aspartate aminotransferase; CHIKV: Chikungunya virus; EEG: electroencephalogram; ELISA: enzyme linked immunoabsorbent assay; HAI: haemagglutination inhibition

#### Authors' contributions

MMA, SA, AFM, VM, JGG, JW, JTP and ESG participated in the data collection, data analysis, and writing of the manuscript. KF, and JC participated in the data analysis, and writing of the manuscript. All authors read and approved the final manuscript.

#### Author details

<sup>1</sup> Pemba Operational Research Unit, Ministry of Health, Pemba, Mozambique.
<sup>2</sup> National Institute of Health, Ministry of Health, Av Eduardo Mondlane 1008, Ministry of Health Main Building, 2nd Floor, PO Box 264, Maputo, Mozambique.
<sup>3</sup> Cabo Delgado Provincial Health Directorate, Pemba, Mozambique.
<sup>4</sup> Pemba Provincial Hospital, Pemba, Mozambique.
<sup>5</sup> Centre for Emerging and Zoonotic Diseases, National Institute for Communicable Disease, National Health Laboratory Service, Sandringham, South Africa.
<sup>6</sup> The Public Health Agency of Sweden, Stockholm, Sweden.
<sup>7</sup> Department of Microbiology, Tumor and Cell Biology, Karolinska Institutet, Stockholm, Sweden.
<sup>8</sup> Faculty of Health Sciences, School of Pathology, University of Witwatersrand, Johannesburg, South Africa.
<sup>9</sup> Community Health Department, Faculty of Medicine, Eduardo Mondlane University, Maputo, Mozambique.

#### Acknowledgements

We thank the entire staff of Pemba Provincial Hospital for their effort and contribution to this investigation. We also thank the patient for consenting to publication of his clinical story during the disease.

#### **Competing interests**

The authors declare that they have no competing interests.

#### Availability of data and materials

All data related to this case are presented in the manuscript. No additional dataset was used.

#### **Consent for publication**

Written informed consent was obtained from the patient for publication of this Case Report and any accompanying images.

#### Funding

This work was supported by funds from the Europe Foundations Initiative into Neglected Tropical Disease (EFINDT).

Received: 27 April 2016 Accepted: 3 February 2017 Published online: 08 February 2017

#### References

- 1. Weaver SC, Lecuit M. Chikungunya virus and the global spread of a mosquito-borne disease. N Engl J Med. 2015;372:1231–9.
- Thiboutot MM, Kannan S, Kawalekar OU, Shedlock DJ, Khan AS, Sarangan G, Srikanth P, Weiner DB, Muthumani K. Chikungunya: a potentially emerging epidemic? PLoS Negl Trop Dis. 2010;4:e623.
- Ratsitorahina M, Harisoa J, Ratovonjato J, Biacabe S, Reynes JM, Zeller H, Raoelina Y, Talarmin A, Richard V, Louis SJ. Outbreak of dengue and Chikungunya fevers, Toamasina, Madagascar, 2006. Emerg Infect Dis. 2008;14:1135–7.
- Moyen N, Thiberville SD, Pastorino B, Nougairede A, Thirion L, Mombouli JV, Dimi Y, Leparc-Goffart I, Capobianchi MR, Lepfoundzou AD, et al. First reported chikungunya fever outbreak in the Republic of Congo, 2011. PLoS ONE. 2014;9:e115938.
- Pages F, Peyrefitte CN, Mve MT, Jarjaval F, Brisse S, Iteman I, Gravier P, Tolou H, Nkoghe D, Grandadam M. Aedes albopictus mosquito: the main vector of the 2007 Chikungunya outbreak in Gabon. PLoS ONE. 2009;4:e4691.
- Ansumana R, Jacobsen KH, Leski TA, Covington AL, Bangura U, Hodges MH, Lin B, Bockarie AS, Lamin JM, Bockarie MJ, et al. Reemergence of chikungunya virus in Bo, Sierra Leone. Emerg Infect Dis. 2013;19:1108–10.

- Mavalankar D, Shastri P, Raman P. Chikungunya epidemic in India: a major public-health disaster. Lancet Infect Dis. 2007;7:306–7.
- Thavara U, Tawatsin A, Pengsakul T, Bhakdeenuan P, Chanama S, Anantapreecha S, Molito C, Chompoosri J, Thammapalo S, Sawanpanyalert P, et al. Outbreak of chikungunya fever in Thailand and virus detection in field population of vector mosquitoes, *Aedes aegypti* (L.) and *Aedes albopictus* Skuse (Diptera: Culicidae). Southeast Asian J Trop Med Public Health. 2009;40:951–62.
- Kularatne SA, Gihan MC, Weerasinghe SC, Gunasena S. Concurrent outbreaks of Chikungunya and Dengue fever in Kandy, Sri Lanka, 2006–07: a comparative analysis of clinical and laboratory features. Postgrad Med J. 2009;85:342–6.
- Rezza G, Nicoletti L, Angelini R, Romi R, Finarelli AC, Panning M, Cordioli P, Fortuna C, Boros S, Magurano F, et al. Infection with chikungunya virus in Italy: an outbreak in a temperate region. Lancet. 2007;370:1840–6.
- Delisle E, Rousseau C, Broche B, Leparc-Goffart I, L'Ambert G, Cochet A, Prat C, Foulongne V, Ferre JB, Catelinois O, et al. Chikungunya outbreak in Montpellier, France, September to October 2014. Euro Surveill. 2015;20(17).
- Cardona-Ospina JA, Villamil-Gomez WE, Jimenez-Canizales CE, Castaneda-Hernandez DM, Rodriguez-Morales AJ. Estimating the burden of disease and the economic cost attributable to chikungunya, Colombia, 2014. Trans R Soc Trop Med Hyg. 2015;109:793–802.
- Kautz TF, Diaz-Gonzalez EE, Erasmus JH, Malo-Garcia IR, Langsjoen RM, Patterson EI, Auguste DI, Forrester NL, Sanchez-Casas RM, Hernandez-Avila M, et al. Chikungunya virus as cause of febrile illness outbreak, Chiapas, Mexico, 2014. Emerg Infect Dis. 2015;21:2070–3.
- Mattar S, Miranda J, Pinzon H, Tique V, Bolanos A, Aponte J, Arrieta G, Gonzalez M, Barrios K, Contreras H, et al. Outbreak of Chikungunya virus in the north Caribbean area of Colombia: clinical presentation and phylogenetic analysis. J Infect Dev Ctries. 2015;9:1126–32.
- 15. Morrison TE. Reemergence of chikungunya virus. J Virol. 2014;88:11644-7.
- Staikowsky F, Talarmin F, Grivard P, Souab A, Schuffenecker I, Le Roux K, Lecuit M, Michault A. Prospective study of Chikungunya virus acute infection in the Island of La Reunion during the 2005–2006 outbreak. PLoS ONE. 2009;4:e7603.
- Ng KW, Chow A, Win MK, Dimatatac F, Neo HY, Lye DC, Leo YS. Clinical features and epidemiology of chikungunya infection in Singapore. Singap Med J. 2009;50:785–90.
- Chhabra M, Mittal V, Bhattacharya D, Rana U, Lal S. Chikungunya fever: a re-emerging viral infection. Indian J Med Microbiol. 2008;26:5–12.
- Renault P, Solet JL, Sissoko D, Balleydier E, Larrieu S, Filleul L, Lassalle C, Thiria J, Rachou E, de Valk H, et al. A major epidemic of Chikungunya virus infection on Reunion Island, France, 2005–2006. Am J Trop Med Hyg. 2007;77:727–31.
- Lemant J, Boisson V, Winer A, Thibault L, Andre H, Tixier F, Lemercier M, Antok E, Cresta MP, Grivard P, et al. Serious acute chikungunya virus infection requiring intensive care during the Reunion Island outbreak in 2005–2006. Crit Care Med. 2008;36:2536–41.
- Pellot AS, Alessandri JL, Robin S, Samperiz S, Attali T, Brayer C, Pasquet M, Jaffar-Bandjee MC, Benhamou LS, Tiran-Rajaofera I, et al. Severe forms of Chikungunya virus infection in a pediatric intensive care unit on Reunion Island. Med Trop (Mars). 2012;72:88–93.
- 22. Cardona-Ospina JA, Henao-SanMartin V, Paniz-Mondolfi AE, Rodriguez-Morales AJ. Mortality and fatality due to Chikungunya virus infection in Colombia. J Clin Virol. 2015;70:14–5.
- Mavalankar D, Shastri P, Bandyopadhyay T, Parmar J, Ramani KV. Increased mortality rate associated with Chikungunya epidemic, Ahmedabad, India. Emerg Infect Dis. 2008;14:412–5.
- Obeyesekere I, Hermon Y. Arbovirus heart disease: myocarditis and cardiomyopathy following dengue and Chikungunya fever—a follow-up study. Am Heart J. 1973;85:186–94.
- 25. Maiti CR, Mukherjee AK, Bose B, Saha GL. Myopericarditis following Chikungunya virus infection. J Indian Med Assoc. 1978;70:256–8.
- Rajapakse S, Rodrigo C, Rajapakse A. Atypical manifestations of Chikungunya infection. Trans R Soc Trop Med Hyg. 2010;104:89–96.
- 27. Gudo ES, Pinto G, Vene S, Mandlaze A, Muianga AF, Cliff J, Falk K. Serological evidence of Chikungunya virus among acute febrile patients in Southern Mozambique. PLoS Negl Trop Dis. 2015;9:e0004146.

- Massangaie M, Pinto G, Padama F, Chambe G, da Silva M, Mate I, Chirindza C, Ali S, Agostinho S, Chilaule D, et al. Clinical and epidemiological characterization of the first recognized outbreak of Dengue virus-type 2 in Mozambigue, 2014. Am J Trop Med Hyg. 2015;94:413–6.
- Sergon K, Njuguna C, Kalani R, Ofula V, Onyango C, Konongoi LS, Bedno S, Burke H, Dumilla AM, Konde J, et al. Seroprevalence of Chikungunya virus (CHIKV) infection on Lamu Island, Kenya, October 2004. Am J Trop Med Hyg. 2008;78:333–7.
- Higa Y, Abilio AP, Futami K, Lazaro MA, Minakawa N, Gudo ES. Abundant Aedes (Stegomyia) aegypti aegypti mosquitoes in the 2014 dengue outbreak area of Mozambique. Trop Med Health. 2015;43:107–9.
- Borgherini G, Poubeau P, Staikowsky F, Lory M, Le Moullec N, Becquart JP, Wengling C, Michault A, Paganin F. Outbreak of Chikungunya on Reunion Island: early clinical and laboratory features in 157 adult patients. Clin Infect Dis. 2007;44:1401–7.
- Schechter MC, Workowski KA, Fairley JK. Unusual presentation of Chikungunya virus infection with concomintant erysipelas in a returning traveler from the Caribbean: a case report. Open Forum Infect Dis. 2014;1:ofu097.
- Torres JR, Leopoldo CG, Castro JS, Rodriguez L, Saravia V, Arvelaez J, Rios-Fabra A, Longhi MA, Marcano M. Chikungunya fever: atypical and lethal cases in the Western hemisphere: a Venezuelan experience. IDCases. 2015;2:6–10.
- Laoprasopwattana K, Kaewjungwad L, Jarumanokul R, Geater A. Differential diagnosis of Chikungunya, dengue viral infection and other acute febrile illnesses in children. Pediatr Infect Dis J. 2012;31:459–63.
- Pinzon-Redondo H, Paternina-Caicedo A, Barrios-Redondo K, Zarate-Vergara A, Tirado-Perez I, Fortich R, Alvis-Guzman N, Mattar S. Risk factors for severity of Chikungunya in children: a prospective assessment. Pediatr Infect Dis J. 2016;35:702–4.
- Rolle A, Schepers K, Cassadou S, Curlier E, Madeux B, Hermann-Storck C, Fabre I, Lamaury I, Tressieres B, Thiery G, et al. Severe sepsis and septic shock associated with Chikungunya virus infection, Guadeloupe, 2014. Emerg Infect Dis. 2016;22:891–4.
- Lee VJ, Chow A, Zheng X, Carrasco LR, Cook AR, Lye DC, Ng LC, Leo YS. Simple clinical and laboratory predictors of Chikungunya versus dengue infections in adults. PLoS Negl Trop Dis. 2012;6:e1786.
- Kee AC, Yang S, Tambyah P. Atypical chikungunya virus infections in immunocompromised patients. Emerg Infect Dis. 2010;16:1038–40.
- Chua HH, Rashid KA, Law WC, Hamizah A, Chem YK, Khairul AH, Chua KB. A fatal case of chikungunya virus infection with liver involvement. Med J Malays. 2010;65:83–4.

- Nkoghe D, Kassa RF, Caron M, Grard G, Mombo I, Bikie B, Paupy C, Becquart P, Bisvigou U, Leroy EM. Clinical forms of Chikungunya in Gabon, 2010. PLoS Negl Trop Dis. 2012;6:e1517.
- Crosby L, Perreau C, Madeux B, Cossic J, Armand C, Herrmann-Storke C, Najioullah F, Valentino R, Thiery G. Severe manifestations of Chikungunya virus in critically ill patients during the 2013–2014 Caribbean outbreak. Int J Infect Dis. 2016;48:78–80.
- Nimmannitya S, Halstead SB, Cohen SN, Margiotta MR. Dengue and chikungunya virus infection in man in Thailand, 1962–1964. I. Observations on hospitalized patients with hemorrhagic fever. Am J Trop Med Hyg. 1969;18:954–71.
- Chandak NH, Kashyap RS, Kabra D, Karandikar P, Saha SS, Morey SH, Purohit HJ, Taori GM, Daginawala HF. Neurological complications of Chikungunya virus infection. Neurol India. 2009;57(2):177.
- 44. Rampal, Sharda M, Meena H. Neurological complications in Chikungunya fever. J Assoc Physicians India. 2007;55:765–9.
- Suryawanshi SD, Dube AH, Khadse RK, Jalgaonkar SV, Sathe PS, Zawar SD, Holay MP. Clinical profile of Chikungunya fever in patients in a tertiary care centre in Maharashtra, India. Indian J Med Res. 2009;4:438–41.
- Taraphdar D, Roy BK, Chatterjee S. Chikungunya virus infection amongst the acute encephalitis syndrome cases in West Bengal, India. Indian J Med Microbiol. 2015;33(Suppl):153–6.
- Tournebize P, Charlin C, Lagrange M. Neurological manifestations in Chikungunya: about 23 cases collected in Reunion Island. Rev Neurol (Paris). 2009;165:48–51.
- Economopoulou A, Dominguez M, Helynck B, Sissoko D, Wichmann O, Quenel P, Germonneau P, Quatresous I. Atypical Chikungunya virus infections: clinical manifestations, mortality and risk factors for severe disease during the 2005–2006 outbreak on Reunion. Epidemiol Infect. 2009;137:534–41.
- 49. Arpino C, Curatolo P, Rezza G. Chikungunya and the nervous system: what we do and do not know. Rev Med Virol. 2009;19:121–9.
- Caglioti C, Lalle E, Castilletti C, Carletti F, Capobianchi MR, Bordi L. Chikungunya virus infection: an overview. New Microbiol. 2013;36:211–27.
- Center for Diseases Control and Prevention. Geographical distribution of Chikungunya. http://www.cdc.gov/chikungunya/geo/. Accessed 30 Jun 2016.

## Submit your next manuscript to BioMed Central and we will help you at every step:

- We accept pre-submission inquiries
- Our selector tool helps you to find the most relevant journal
- We provide round the clock customer support
- Convenient online submission
- Thorough peer review
- Inclusion in PubMed and all major indexing services

Submit your manuscript at www.biomedcentral.com/submit

• Maximum visibility for your research

