

CASE REPORT

Open Access

Pseudomonas aeruginosa keratitis misdiagnosed as fungal keratitis by in vivo confocal microscopy: a case report

Jiaxu Hong^{1,3,4}, Qihua Le¹, Sophie X Deng², Wenjun Cao¹ and Jianjiang Xu^{1*}

Abstract

Background: To report a case of non-typical *Pseudomonas aeruginosa* keratitis that was misdiagnosed as fungal keratitis by *in vivo* confocal microscopy.

Case presentation: A 37-year-old Chinese woman presented with a 2-week history of increasing pain and redness of the right eye. She was started on hourly topical fortified tobramycin and levofloxacin by the referring doctor without improvement. She denied any improvement of her symptoms and signs. On examination, she had a large central corneal ulcer extending to the peripheral cornea. Further symptoms included a satellite lesion, intense conjunctival injection and marked corneal oedema. The corneal scrape was not performed initially because of the deep infiltrate in the stroma. The patient was examined by *in vivo* confocal microscopy. Confocal microscopy images showed hyper-reflective, thin, and branching interlocking linear structures in the stroma that were 5–8 μm in width and 200–400 μm in length. The morphology was consistent with that of fungus. However, the histopathological examination, Gram stain, and culture of the cornea only confirmed the presence of a *Pseudomonas* species within the deep strom. No fungal element was found. The pathogen was sensitive to ciprofloxacin, gentamicin, levofloxacin, tobramycin and amikacin.

Conclusion: This case reports the potential for a false positive finding of fungus in *Pseudomonas aeruginosa* keratitis and emphasizes the importance of bacterial culture and antibiotic susceptibility testing in the management of microbial keratitis.

Keywords: *Pseudomonas aeruginosa* keratitis, Fungal keratitis, *In vivo* confocal microscopy

Background

In vivo confocal microscopy (IVCM) enables microstructural analysis of the cornea. Multiple articles reported that amoebic, bacterial, and fungal organisms were detected *in vivo* in infectious keratitis [1]. *Pseudomonas aeruginosa* keratitis (PAK) usually progresses rapidly and presents with suppurative stromal infiltrate and marked mucopurulent exudate. However, there are few articles reporting the IVCM finding of PAK [2]. In this report, we present a case of non-typical PAK that was misdiagnosed as fungal keratitis by IVCM.

Case presentation

A 37-year-old Chinese woman presented with a 2-week history of increasing pain and redness of the right eye. She denied any history of ocular trauma or contact lens wear. Her ocular history included bilateral high myopia and retinal detachment in the left eye in twelve years prior. She had no known drug allergies and no systemic infections at the time of her presentation. She was started on hourly topical fortified tobramycin and levofloxacin by the referring doctor without improvement. She denied any improvement of her symptoms and signs. A septic screening, including a chest x-ray and blood cultures, was negative.

On examination, her best-corrected visual acuities were light perception in the right and non-light perception in the left. She had a large central corneal ulcer (Figure 1A)

* Correspondence: jianjiangxu@126.com

¹Department of Ophthalmology and Visual Science, Eye, Ear, Nose, and Throat Hospital, School of Shanghai Medicine, Fudan University, 83 Fenyang Road, Shanghai 200031, China

Full list of author information is available at the end of the article

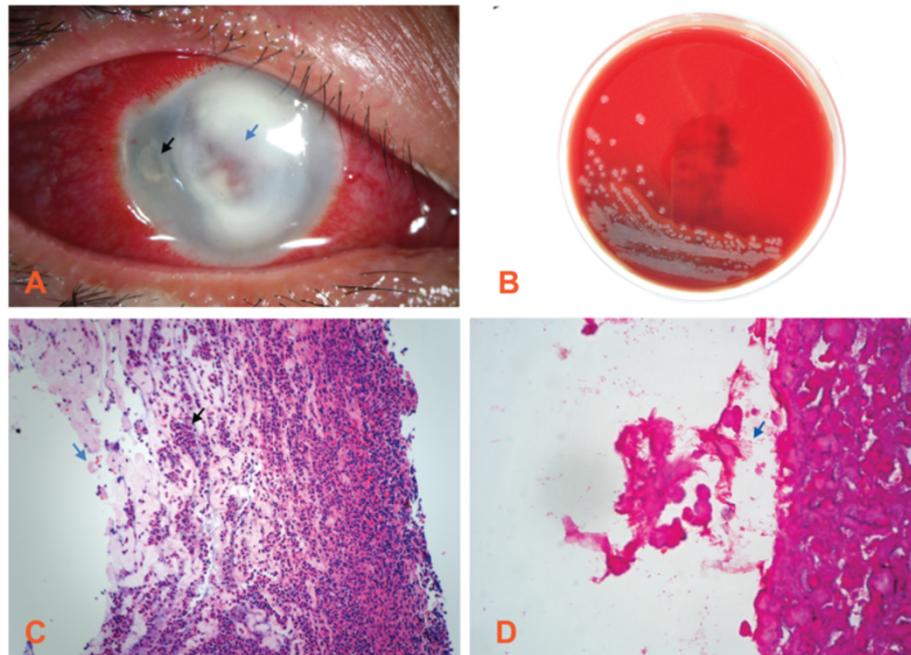

Figure 1 A *Pseudomonas aeruginosa* keratitis case. **(A)** Slit lamp microscopic image of severe central corneal infiltrate (blue arrow) with intensive conjunctival injection and a temporal satellite lesion (black arrow). Magnification: $\times 10$. **(B)** Microbiological cultures obtained from a superficial corneal swab showed the presence of *Pseudomonas aeruginosa*. **(C)** Hematoxylin and eosin stains demonstrate that the corneal specimen contains numerous polymorphonuclear leukocytes (black arrow) and the epithelium and endothelium are absent (blue arrow). The lamellar architecture is lost and the frayed collagen is the result of widespread collagenolysis. Magnification: $\times 40$. **(D)** Gram staining shows that *Pseudomonas* species could be found in the corneal deep stroma, which appear as short stubby rods and are Gram negative (blue arrow). Magnification: $\times 100$.

extending to the peripheral cornea. A satellite lesion, intense conjunctival injection, and marked corneal oedema were present. The corneal scrape was not performed initially because of the deep infiltrate in the stroma. The patient was examined with an IVCM (Heidelberg Engineering, Heidelberg, Germany). Interestingly, IVCM images showed hyper-reflective, thin, and branching interlocking linear structures in the stroma that were 5–8 μm in width and 200–400 μm in length. The morphology was consistent with that of fungus by other articles (Figure 2A and B). These hyper-reflective structures were surrounded by infiltration of inflammatory cells (Figure 2C and D). Topical amphotericin B, natamycin, and systemic itraconazole were initiated immediately. A penetrating keratoplasty was performed after perforation occurred 3 days later. However, the histopathological examination, Gram stain, and culture of the cornea only confirmed the presence of a *Pseudomonas* species deep within the stroma (Figure 1B–D). No fungal element was found. The pathogen was sensitive to ciprofloxacin, gentamicin, levofloxacin, tobramycin and amikacin.

Discussion

Diagnosis of PAK can be challenging if patients show the development of satellite lesions which are often cited as a hallmark of fungal keratitis [3]. Although IVCM has

been used more frequently to diagnose fungal keratitis, false positive results have been reported. Shi *et al.* first reported that IVCM may not be useful in all patients with fungal keratitis, especially at the late stage when a low number of hyphae are difficult to identify [4]. Hau *et al.* also found that *Nocardia* and other bacterial keratitis could be misdiagnosed as fungal keratitis by IVCM, because linear hyphae-like opacities can be easily confused with fungal hyphae [5]. In addition, Vaddavalli *et al.* demonstrated that the subjects of 4 of 45 bacterial keratitis cases were misdiagnosed as having fungal filaments on confocal microscopy [6]. Notably, although the *in vitro* culture results indicated that the *Pseudomonas* species in this case was sensitive to levofloxacin and tobramycin, the patients seemed to be initially unresponsive to hourly topically-fortified tobramycin and levofloxacin eye drops. A possible explanation is that most of the pathogen was located in the deep stroma which may make it hard for the drugs to reach an effective concentration. In addition, because *Pseudomonas aeruginosa* and fungal keratitis are not exclusive of each other, and the patient first received anti-fungal treatment followed by antibiotic treatment, it seemed that the co-infection was possible. However, no fungus was identified in the microbiological smear, culture, or on histological examinations.

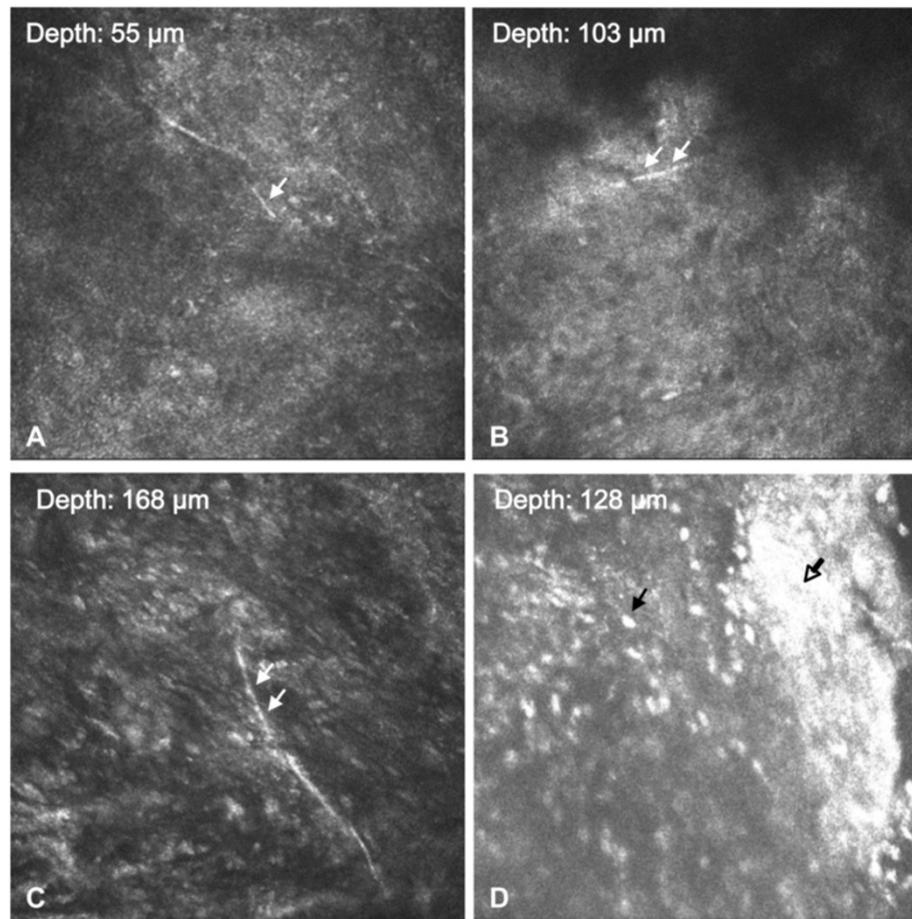

Figure 2 In vivo confocal microscopy examination. (A~C) Images from different depth show hyper-reflective branching hyphae-like bodies (white arrow) could be identified in the cornea. (D) Infiltration of inflammatory cells (black arrow) and necrotic tissues (hollow arrow). Magnification: x800.

Thus far, no articles have reported comparisons of the differences among IVCM findings between fungal and pseudomonas keratitis. It has been reported that the diagnostic accuracy of microbial keratitis by confocal microscopy is mainly dependent on observer experience [5]. Difficulty in distinguishing host cells from pathogenic organisms limits the value of IVCM as a stand-alone tool in differentiating different kinds of microbial keratitis. The common criterion used for the identification of fungal filaments by IVCM was the presence of highly reflective filaments varying in size between 3 and 8 μm. These filaments were of uniform width with an irregular branching pattern and were not seen in isolation. Other linear structures that could be confused with fungal filaments included nerve fibers, collagen fibrils, scar tissue, blood vessels, and striae [6].

Conclusion

To our knowledge, this is the first report of PAK that was misdiagnosed as fungal keratitis by IVCM. This case

reports the potential for false positive findings of fungus in PAK and emphasizes the importance of bacterial culture and antibiotic susceptibility testing in the management of microbial keratitis.

Consent

Written informed consent was obtained from the patient for publication of this case report and any accompanying images. A copy of the written consent is available for review by the editor-in-chief of this journal.

Abbreviations

IVCM: *In vivo* confocal microscopy; PAK: Pseudomonas aeruginosa keratitis.

Competing interests

The authors declare that they have no competing interests.

Authors' contributions

JH and JX have made contributions to conception and design, acquisition of data, and analysis interpretation of data. SD and QL have been involved in drafting the manuscript or revising it critically for important intellectual content. WC, JH and JX have given final approval of the version to be published. All authors read and approved the final manuscript.

Acknowledgements

The authors were supported by grants from the California Institute for Regenerative Medicine (SD) and the National Eye Institute (D); the Key Clinic Medicine Research Program, the Ministry of Health, China (JX); the National Science and Technology Research Program, the Ministry of Science and Technology, China (JX); and the National Natural Science Foundation of China (JH, JX); Scientific Research Program, Science and Technology Commission of Shanghai Municipality, Shanghai (JX, JH). The sponsor or funding organization had no role in the design or conduct of this research.

Financial support

The authors were supported by grants from the Key Clinic Medicine Research Program, the Ministry of Health, China (201302015); National Science and Technology Research Program, the Ministry of Science and Technology, China (2012BAI08B01); National Natural Science Foundation of China (81170817, 81200658, 81300735, 81270978, U1205025, and 81330022); Scientific Research Program, Science and Technology Commission of Shanghai Municipality, Shanghai, China (13441900900, 13430720400, 134119a8800, 13430710500). The sponsor or funding organization had no role in the design or conduct of this research.

Author details

¹Department of Ophthalmology and Visual Science, Eye, Ear, Nose, and Throat Hospital, School of Shanghai Medicine, Fudan University, 83 Fenyang Road, Shanghai 200031, China. ²Cornea Division, Jules Stein Eye Institute, University of California, Los Angeles, CA 90095, USA. ³School of Life Sciences, Xiamen University, Fujian Provincial Key Laboratory of Ophthalmology and Visual Science, Xiamen 361005, China. ⁴Schepens Eye Research Institute, Harvard Medical School, Boston, Massachusetts 02114, USA.

Received: 29 April 2014 Accepted: 11 December 2014

Published: 13 December 2014

References

1. Niederer RL, McGhee CN: Clinical in vivo confocal microscopy of the human cornea in health and disease. *Prog Retin Eye Res* 2010, **29**(1):30–58.
2. de Rojas Silva MV, Abalades MJ, Díez-Feijóo E, Yáñez PM, Javaloy J, Sánchez-Salorio M: Confocal microscopy and histopathological examination of diffuse lamellar keratitis in an experimental animal model. *J Refract Surg* 2007, **23**(3):299–304.
3. Chaurasia S, Muralidhar R, Das S, Vaddavalli PK, Garg P, Gopinathan U: Pseudomonas keratitis with satellite lesions: an unusual presentation. *Br J Ophthalmol* 2010, **94**(10):1409–1410.
4. Shi W, Li S, Liu M, Jin H, Xie L: Antifungal chemotherapy for fungal keratitis guided by in vivo confocal microscopy. *Graefes Arch Clin Exp Ophthalmol* 2008, **246**(4):581–586.
5. Hau SC, Dart JK, Vesaluoma M, Parmar DN, Claerhout I, Bibi K, Larkin DF: Diagnostic accuracy of microbial keratitis with in vivo scanning laser confocal microscopy. *Br J Ophthalmol* 2010, **94**(8):982–987.
6. Vaddavalli PK, Garg P, Sharma S, Sangwan VS, Rao GN, Thomas R: Role of confocal microscopy in the diagnosis of fungal and acanthamoeba keratitis. *Ophthalmology* 2011, **118**(1):29–35.

doi:10.1186/1756-0500-7-907

Cite this article as: Hong *et al.*: Pseudomonas aeruginosa keratitis misdiagnosed as fungal keratitis by in vivo confocal microscopy: a case report. *BMC Research Notes* 2014 **7**:907.

Submit your next manuscript to BioMed Central
and take full advantage of:

- Convenient online submission
- Thorough peer review
- No space constraints or color figure charges
- Immediate publication on acceptance
- Inclusion in PubMed, CAS, Scopus and Google Scholar
- Research which is freely available for redistribution

Submit your manuscript at
www.biomedcentral.com/submit

