CASE REPORT



Open Access

Familial hepatocellular carcinoma in an endemic area: two case reports

CrossMark

Elroy P. Weledji^{1*}, Dickson S. Nsagha², George Enoworock³ and Maurice Mouladje³

Abstract

Background: Hepatocellular carcinoma (HCC) usually affects patients aged 50–70 years but earlier onset (25–40 years) may occur in hepatitis B endemic areas. 70–90 % of HCC develop on a background of cirrhosis. However, hepatitis B virus is directly oncogenic and can cause HCC in the absence of cirrhosis. This may represent a major cause of death from late diagnosis in resource-limited areas.

Case presentation: We report a black African family in which clinical diagnosis of HCC was made on two male siblings in the south west region of Cameroon.

Conclusions: The highest risk for HCC may occur in families in which a hereditary component may be acting in concert with hepatitis B virus. In all cases of HCC, it is important to screen all first degree relatives to detect early and asymptomatic disease.

Keywords: Hepatocellular carcinoma, Fibrolamellar variant, Hepatitis B, Genetics

Background

Hepatocellular carcinoma (HCC) is the fifth most common cancer worldwide, with more than 80 % of cases found in endemic areas of hepatitis B such as Africa or East Asia. The rising incidence in the West is due to increasing incidence of hepatitis C infection [1]. 70–90 % of HCC develop on background of cirrhosis. Hepatitis B is strongly associated (100 fold increase in risk) and alcoholic cirrhosis is the commonest predisposing factor in the Western world. HCC occurs from the processes of chronic injury and regeneration (cirrhosis), and dysplasia. Thus it usually affects patients aged 50–70 years [2]. However, hepatitis B virus (HBV) is directly oncogenic by incorporating into host genetic material and can cause HCC in the absence of cirrhosis. Thus an earlier onset (25–40 years) may be seen in endemic areas with earlier exposure [2–4]. The rare fibrolamellar variant in non-cirrhotic livers of young adults is a distinct entity not associated with hepatitis B infection. It is due to a heterozygous deletion on chromosome 19 that encodes a functional

*Correspondence: elroypat@yahoo.co.uk

¹ Department of Surgery, Faculty of Health Sciences, University of Buea, PO Box 126, Limbe, S.W. Region, Buea, Cameroon

Full list of author information is available at the end of the article



chimeric protein (DNAJB1-PRKACA) and characterized by being less aggressive with a normal alpha-fetoprotein (AFP) tumour marker and a female predominance [5, 6]. This is in contrast to conventional HCC which has a twofold to fourfold male predominance and occurs mostly in hepatitis B endemic areas [5]. Chronic hepatitis, cirrhosis of the liver, and HCC are known to be related to the hepatitis B surface antigen (HBsAg) positive rate suggesting the possibility of maternal transmission [4, 7]. The genetic abnormality that lead to HCC are not yet known but new genetic markers for diagnosis of hepatitis C related HCC have been demonstrated [8]. Only limited attention has been given to the role of primary genetic factors in HCC, but scattered anecdotal reports have identified familial aggregations of HCC (Table 1) [7]. Being rare familial fibrolamellar HCC has never been reported [6]. We propose that greater attention should be given to the role of primary genetic factors in HCC and that appropriate consideration be given to interaction with environmental factors, such as HBV infection and aflatoxin exposures [6, 9].

Case presentation

A 35-year- old black African male presented with a 3-month history of fever, and vague upper abdominal pain and progressive abdominal distension. This was

© 2015 Weledji et al. This article is distributed under the terms of the Creative Commons Attribution 4.0 International License (http://creativecommons.org/licenses/by/4.0/), which permits unrestricted use, distribution, and reproduction in any medium, provided you give appropriate credit to the original author(s) and the source, provide a link to the Creative Commons license, and indicate if changes were made. The Creative Commons Public Domain Dedication waiver (http://creativecommons.org/publicdomain/zero/1.0/) applies to the data made available in this article, unless otherwise stated.

Table 1 Familial hepatocellular carcinoma

Kaplan and Cole [20]	3 male adult siblings aged 64, 49 and 44
Hagstrom and Baker [21]	3 male siblings aged 11, 22 and 31
Denison et al. [22]	Familial hepatoma on background micro- nodular cirrhosis
Ohbayashi et al. [17]	Familial clustering of asymptomatic carriers
Gilmore et al. [29]	3 or 4 male siblings in Chinese family
Lynch et al. [7]	2 familial aggregations in Costa Rica
Harvey et al. [23]	3 male siblings aged 33, 43, 46
Chang et al. [24]	2 pairs of young brothers (5 and 7years) and (9 and 7years)
Lok et al. [25]	Morbidity and mortality from chronic hepati- tis B virus infection in family members
Alberts et al. [26]	Clustering of hepatocellular carcinoma in Alaska Native families
Weledji et al. [3] BMC Research notes	2 male siblings aged, 24 and 35 in endemic area in Cameroon

associated with rapid weight loss and anorexia. He also complained of difficulty in breathing because of the abdominal distension and could only sleep upright whilst sitting on a chair. He had no altered bowel habit and the stools and urine were of normal colour. There was no past history of jaundice or hepatitis and he did not smoke nor consumed alcohol. He had his normal childhood vaccinations. The patient had been otherwise healthy and working for an airline hotel company. His younger brother had died 9 years previously, aged 24, from liver cancer. He had undergone an 'open and close' laparotomy for a large HCC on the left lobe. His symptoms and signs were almost the same as his sibling. He had moderate ascites but no stigmata of chronic liver disease. He suffered agonizing pain in the terminal stage of the illness for which I palliated with narcotics. On examination of the senior brother 9 years after, apart from the respiratory distress the vital signs were within normal limits. He was not jaundice, but cachetic with gross ascites. There was severe bilateral pitting oedema of the legs with no palpable lymphadenopathy. There was a palpable non-tender nodular liver in the epigastrium but no peripheral stigmata of chronic liver disease such as leuconychia, palmar erythema, spider naevi, koilonychia, clubbing, jaundice, splenomegaly etc. An Upper gastrointestinal endoscopy in the early stage of his illness had revealed a healed antral ulcer but no oesophageal varices. An ultrasound scan confirmed ascites and a heterogenous mass of 9 cm in the left lobe of the liver. There were also few nodules in the right lobe with greatest diameter of 4 cm. There was no paraortic lymphadenopathy nor splenomegaly. The picture was consistent with HCC of a nodular type (Fig. 1). A chest X-ray was normal. A hepatitis screen for HBsAg and hepatitis C virus antibody (HCV Ab), along

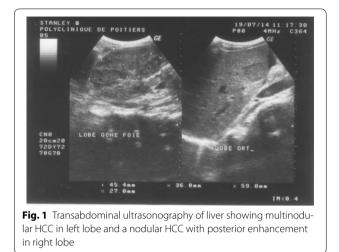

with human immunodeficiency virus (HIV) serology were negative. His haemoglobin level was normal (14 g/ dl). Liver function tests and serum biochemistry were not available but serum alpha fetoprotein was within the normal limits (1.14; normal range <8.5 ng/ml). A diagnostic ascitic tap demonstrated a yellowish exudate (protein 50.3 g/lg/l) with predominantly lymphocytes consistent with malignancy or inflammation. He was put on a saltfree diet and commenced on spironolactone 100 mg/day for 5 days which was increased to 200 mg/day thereafter. The malignant ascites remained refractory and a therapeutic paracentesis, with intravenous colloid replacement removed 3 l ascitic fluid per day for 3 days. His respiratory distress subsided and pitting oedema diminished. Just as we planned to do a percutaneous biopsy of the liver lesion, he deteriorated rapidly, with generalized weakness that required assistance with his oral feeding. He died a few days after.

Conclusions

With respect to the natural history of hepatitis B, it takes 10 years to develop chronic hepatitis, 20 years to develop cirrhosis and 30 years to develop HCC [3, 4]. The rapid development of ascites, increasing liver size or jaundice, in a patient with known cirrhosis would always suggest HCC [4]. Although there was no histological verification, a clinical diagnosis of early-onset HCC was made in the two male siblings based on the fever, weight loss, right hypochondrial pain from nodular liver lesions and refractory ascites. There was no evidence of portal hypertension as there was no stigmata of chronic liver disease, the ascites was exudative and the ultrasonic examination did not reveal an underlying cirrhosis [10]. The bilateral limb oedema was due to hypoalbuminaemia more from nutritional insufficiency than from liver dysfunction. The differential diagnosis would include the rare fibrolamellar

variant of HCC (FHCC) especially as the hepatitis screen was negative and it typically affects adolescents and young adults with often no coexistent liver disease nor history of hepatitis B infection [8]. Although FHCC mostly occurs in non-hepatitis B endemic areas, some cases have been reported in relatively endemic areas [11]. It is characterized by the lack of symptoms until the tumour is sizeable and is thus often advanced when diagnosed as in these siblings. Serum neurotensin, a new tumour marker for FHCC may discriminate it from HCC especially as a negative or normal value of alpha feto-protein tumour marker does not exclude an HCC [6]. Alpha feto-protein tumour marker is elevated in only 50-60 % of cases of HCC [12]. Global gene expression profiling revealed a small set of genes, SPINK 1, a secretory trypsin inhibitor as a potential HCC marker [13]. Although operator dependent, ultrasound scan is capable of detecting 2 cm lesions, but further characterization by computed tomography (CT) or magnetic resonance imaging (MRI) is necessary [14]. Biopsy is usually not indicated except in specialist centres, or in inoperable cases. It is considered to carry a risk (1-2%) of tumour seeding along the needle track, which may convert an operable tumour into an inoperable one [15]. A CT scan with or without biopsy of non-tumour liver is useful if in doubt of an underlying liver disease. CT chest \pm bone scintigraphy would also exclude extrahepatic disease [3]. Tumour differentiation and vascular invasion are important predictors of survival after surgical resection or liver transplantation for HCC [16].

There must be a genetic basis for the aggressive liver malignancy occurring in two siblings during their early adulthood. It is unlikely to be by chance. The early age of onset especially in the 24-year old, harbour important implication for hereditary susceptibility to this lesion [6, 17]. Being in an endemic area it is very likely that the brothers were carriers of HBsAg. Even though the serology was negative, occasionally infection without detectable serum HBsAg occurs. In these cases hepatitis B virus DNA (HBVDNA) and hepatitis B core antibody (HBcAb) tests would be mandatory [18]. In addition changes in HBsAg variants in carrier children before and after universal vaccination have been reported [19]. Up to 20 % of the population in these highly endemic areas may be asymptomatic HBsAg positive chronic carriers [1, 4]. Vertical transmission of the hepatitis B virus is probably a major reason for the high incidence of hepatitis B infection in the endemic areas, infants acquiring the virus from infected mothers in utero, at birth or shortly after birth (Fig. 1) [4]. With the impaired immunity of the baby compared with later life the infant is then at increased risk of developing persistent hepatitis B carriage, chronic active hepatitis, progressive liver damage

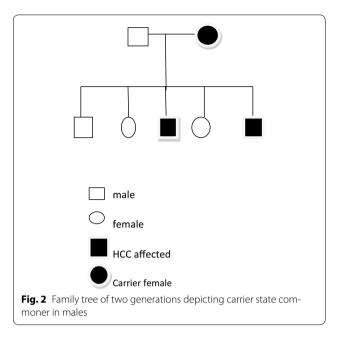

and hepatocellular cancer [4]. The reason for some individuals becoming chronic HBsAg carriers, with development of chronic liver disease or HCC in their adult years remains unclear. Genetic contribution may thus explain the presence of healthy or non-healthy carriers of HBsAg [4, 6]. The earlier onset of HCC in the younger sibling may indicate a greater genetic contribution to persistent infection than in the older sibling. Familial occurrence of HCC was first reported by Kaplan and Cole which involved 3 male adult siblings aged 64, 49 and 44 [20]. Hagstrom and Baker described HCC in 3 male siblings aged 11, 22 and 31 and with no evidence of associated hepatic disease [21]. Denison et al. reported familial hepatoma on a background micronodular cirrhosis associated with hepatitis-associated antigen [22]. Lynch et al. reported two familial aggregations of HCC from Costs Rica [7]. The maternal transmission of HBsAg and susceptibility to HCC as suggested by the pattern of involvement, with the mother and three sons (one of a different father) affected was demonstrated by Harvey et al. [23]. Chang et al. reported fraternal hepatocellular carcinoma in young children in two families [24]. Alberts et al. reported clustering of hepatocellular carcinoma in Alaska native families [25]. Lok et al. Revealed the morbidity and mortality from chronic hepatitis B virus infection in family members of patients with malignant and nonmalignant hepatitis B virus-related chronic liver disease [26]. Gilmore et al. observed familial clustering of HCC in a Chinese family and concluded that HCC observed in 3 or 4 male siblings even in the presence of hepatitis B infection seemed statistically unlikely to occur by chance [27]. It was therefore suggested that another risk factor

such as environmental (aflatoxin from fermented crops) exposure in certain parts of Africa and/or genetic factors may be involved [8, 28, 29]. Being rare, familial fibrolamellar hepatocellular carcinoma clustering has never been reported [7, 30, 31]. HCC-prone families of the type reported here could provide powerful models for studying the preventive measures of a hepatitis B vaccination [32, 33]. It would seem prudent that hepatitis vaccination be given the highest priority to those individuals where the HCC yield is increased. The optimum timing for immunization in conjunction with the administration of hepatitis B immunoglobulin at a contralateral site is immediately after birth or within 12 h [34]. We suggest a more extensive investigation of the genetic hypothesis of HCC and its variant (FHCC).

Although not histologically verified because of the refractory ascites and minimal resources including autopsy, our observations document familial clustering of HCC. The highest risk for HCC may occur in families in which a hereditary component may be acting in concert with hepatitis B virus. In all cases of HCC it is therefore important to screen for genetic markers of HCC in all first degree family members and selected second degree relatives so as to detect early and asymptomatic disease (Fig. 2).

Consent

"Written informed consent was obtained from the parents of the deceased for publication of this case report and any accompanying images. A copy of the written consent is available for review by the Editor-in-Chief of this journal."

Additional file

Additional file 1. Familial hepatocellular carcinoma.

Abbreviations

HCC: hepatocellular carcinoma; FHCC: fibrolamellar hepatocellular carcinoma; HepBsAg: hepatitis B surface antigen; HCV Ab: hepatitis C antibody; HBDNA: hepatitis B DNA; HBCAb: hepatitis B core antibody.

Authors' contributions

EPW was the main researcher and carried out literature search, DSN provided some public health advice, GE was the pathologist who assisted with the laboratory investigations and MM was the clinical biologist who ensured the alpha-fetoprotein test was done. All authors read and approved the final manuscript.

Author details

¹ Department of Surgery, Faculty of Health Sciences, University of Buea, PO Box 126, Limbe, S.W. Region, Buea, Cameroon. ² Department of Public Health, Faculty of Health Sciences, University of Buea, Buea, Cameroon. ³ Department of Pathology, Regional Hospital Buea, Buea, Cameroon.

Acknowledgements

We acknowledge the parents of the patients who within a low income and resource-limited setting worked extremely hard to support their sons in their

illness. We acknowledge the quarterly research allowance to university lecturers from the Ministry of Higher Education, Cameroon.

Compliance with ethical guidelines

Competing interests

The authors declare that they have no competing interests.

Received: 26 January 2015 Accepted: 18 August 2015 Published online: 05 September 2015

References

- Bosch FX, Ribes J, Diaz M, Cleries R. Primary liver cancer: world-wide incidence and trends. Gastroenterology. 2004;127:S5–16.
- European Association for the study of the liver. European organization for research and treatment of cancer. EASL–EORTC clinical practice guidelines management of hepatocellular carcinoma. Eur J Cancer. 2012;5:599–641.
- Weledji EP, Enoworock G, Ngowe NM, Nsagha D. How grim is hepatocellular carcinoma. Ann Med Surg. 2014;3:71–6.
- Fattovich G, Brollo L, Giustina G. Natural history and prognostic factors for chronic hepatitis type B. Gut. 1991;32:294–8.
- Stipa F, Yoon SS, Liau KH, et al. Outcome of patients with fibrolamellar hepatocellular carcinoma. Cancer. 2006;106(6):1331–8.
- Torbenson M. Fibrolamellar carcinoma: 2012 update. Scientifica (Cairo). 2012;2012:743790.
- Lynch HT, Srivatanskul P, Phornthutkul K, Lynch JF. Familial hepatocellular carcinoma in an endemic area of Thailand. Cancer Genet Cytogenet. 1984;11(1):11–8.
- Saad Y, El-Seraty M, Eldin MJ, Abdellatif Z, Khatab H, Elbaz T, Elgarem H. New genetic markers for diagnosis of hepatis C related hepatocellular carcinoma in Egyptian patients. J. Gastrointest Liver Dis. 2013;22(4):419–25.
- 9. Peers FJ, Boach FX, Kaldor JM. Aflatoxin exposure, hepatitis B virus and liver cancer in Swaziland. Int J Cancer. 1987;39:545–53.
- Child CG, Turcotte JG. Surgery and portal hypertension. In: Child CG, editor. The liver and portal hypertension. Saunders: Philadelphia; 1964. p. 50–64.
- 11. Yen JB, Chang KW. Fibrolamellar hepatocellular carcinoma—report of a case. Chang Gung Med J. 2009;32(3):336–9.
- Forner A, Reig M, Bruix J. Alpha-fetoprotein for hepatocellular carcinoma diagnosis: the demise of a brilliant star. Gastroenterology. 2009;137:26–9.
- Marshall A, Lukk M, Kutter C, Davies S, Alexander G, Odom DT. Global gene expression profiling reveals SPINK 1 as a potential hepatocellular carcinoma marker. PLoS One. 2013;8(3):e59459.
- Forner A, Vilana R, Ayuso C, Bianchi L, Solé M, Ayuso J, et al. Diagnosis of hepatic nodules 20 mm or smaller in cirrhosis: prospective validation of the noninvasive diagnostic criteria for hepatocellular carcinoma. Hepatology. 2008;47:97–104.
- Silva MA, Hegab B, Hyde C, Guo B, Buckels JAC, Mirza DF, et al. Needle track seeding following biopsy of liver lesions in the diagnosis of hepatocellular cancer: a systematic review and meta-analysis. Gut. 2008;57:1592–6.
- Sala M, Fuster J, Llovet JM, Navasa M, Sole M, et al. High pathological risk of recurrence after surgical resection for hepatocellular carcinoma: an indication for salvage liver transplantation. Liver Transpl. 2004;10:1294–300.
- Ohbayashi A, Okoshi K, Mayum M. Familial clustering of asymptomatic carriers of Australia antigen and patients with chronic liver disease or primary liver cancer. Gastroenterology. 1972;62:618–25.
- Blumberg B, Friedlander J, Woodside A, et al. Hepatitis and Australia antigen Autosomal recessive inheritance of susceptibility to infection in humans. Proc Natl Acad Sci USA. 2005;102:1108–45.
- Hsu HY, Chang MH, Liaw SH, Ni YH, Chen HL. Changes in hepatitis B surface antigen variants in carrier children before and after universal vaccination in Taiwan. Hepatology. 1999;30:1312–7.
- Kaplan L, Cole SL. Fraternal primary hepatocellular carcinoma in 3 male adult siblings. Am J Med. 1965;39:305.17–11.17.

- Hagstrom RM, Baker TD. Primary hepatocellular carcinoma in 3 male siblings. Cancer. 1968;22:142–50.
- Denison EK, Peters RL, Reynolds TB. Familial hepatoma with hepatitisassociated antigen. Ann Intern Med. 1971;74:391–4.
- Harvey VJ, Woodfield G, Robert JC. Maternal transmission of hepatocellular carcinoma. Cancer 1984;54(7):1360–3.
- Chang MH, Hsu HC, Lee CY, Chan DS, Lee CH, Lin KS. Fraternal hepatocellular carcinoma in young children in two families. Cancer 1984;53(8):1807–10.
- Alberts SR, Lanier AP, McMahon BJ, Harpster A, Bulkow LR, Heyward WL, Murray C. Clustering of hepatocellular carcinoma in Alaska Native families. Genet Epidemiol 1991;8(2):127–39.
- Lok ASF, Lai CL, Chang AT, Lau TY, Leung EK, Wong LS. Morbidity and mortality from chronic hepatitis B virus infection in family members of patients with malignant and non-malignant hepatitis B virus—related chronic liver diseases. Hepatology 1991;13(5):834–7.
- 27. Lok ASF, Lai CL. Factors determining the development of hepatocellular carcinoma in hepatitis B surface antigen carriers. Cancer 1988;61(7):1287–91.

- Hsu HC, Lin WS, Tsai MJ. Hepatitis B surface antigen and hepatocellular carcinoma in Taiwan. With special reference to types and localization of HBsAg in the tumour cells. Cancer 1983;52(10):1825–32.
- 29. Gilmore IT, Harrison JM, Parkins RA. Clustering of hepatitis B virus infection and hepatocellular carcinoma in a family. J Soc Med. 1981;74:843–5.
- Honeyman J, Simon EP, Robine N, Chiaroni-Clarke R, Darcy DG, Isabel IP, et al. Detection of a recurrent DNAJB1-PRKACA chimeric transcript in fibrolamellar hepatocellular carcinoma. Science. 2014;343(6174):1010–4.
- Ward SC, Waxman S. Fibrolamellar carcinoma: a review with focus on genetics and comparison to other malignant primary liver tumors. Semin Liver Dis. 2011;31(1):61–70.
- Dienstag JL, Cladd ES, Atul KB, Szimuvers W. Hepatitis B vaccine administered to chronic carriers of hepatitis B surface antigen. Ann Intern Med. 1982;96:573–9.
- 33. Blumberg B, London NT. Hepatitis B virus and the prevention of primary hepatocellular cancer. N Eng J Med. 1981;304:782–4.
- 34. Zuckerman AJ. Hepatitis B vaccines. Viral Ther. 1986;13:1-4.

Submit your next manuscript to BioMed Central and take full advantage of:

- Convenient online submission
- Thorough peer review
- No space constraints or color figure charges
- Immediate publication on acceptance
- Inclusion in PubMed, CAS, Scopus and Google Scholar
- Research which is freely available for redistribution

Submit your manuscript at www.biomedcentral.com/submit

BioMed Central